THATIPAMULA VENKATARAMANA 10/11/2022 11:44:54

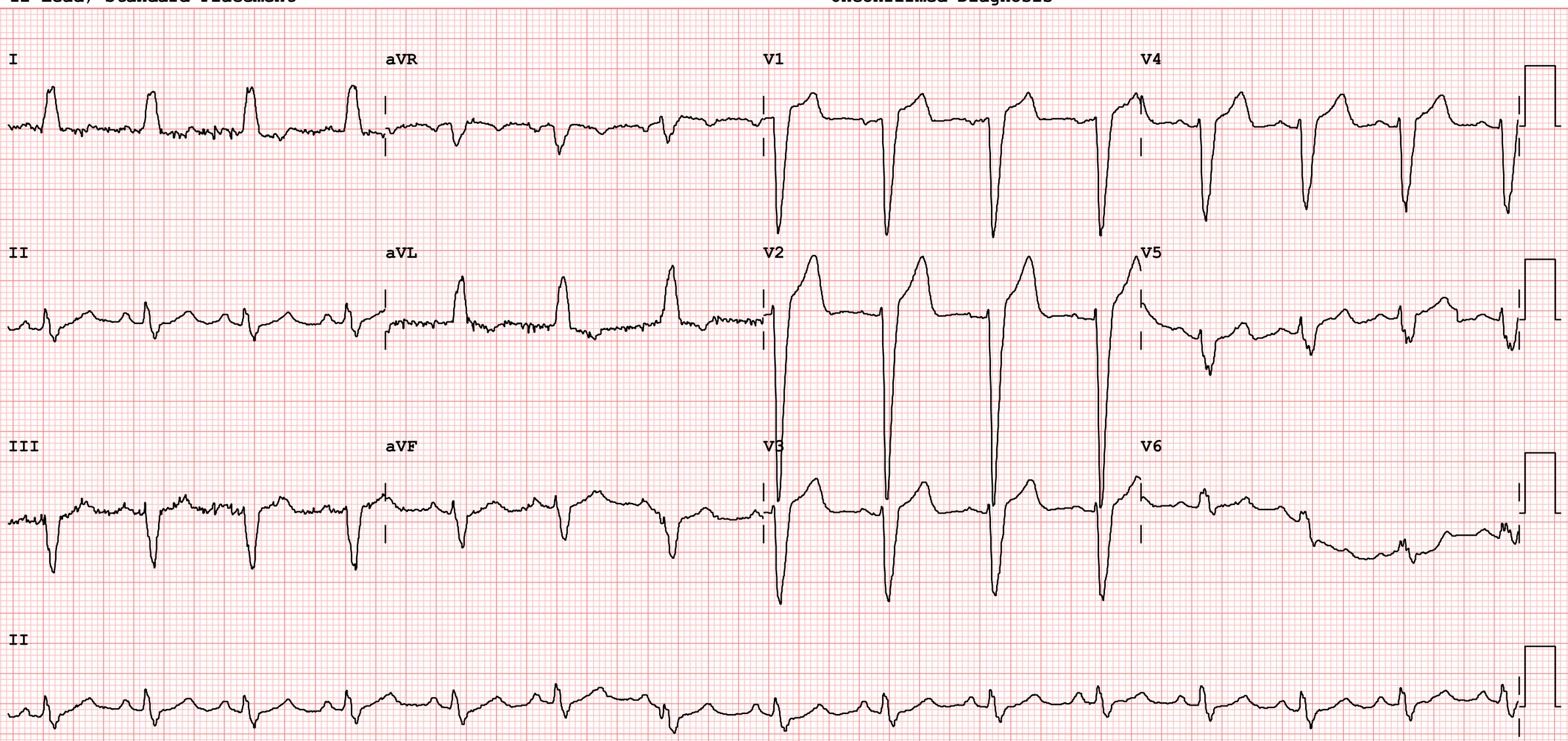
52 Years Male SRINIVASA HEART CENTRE,HNK,WGL.

Rate	87	. ATRIAL FIBRILLATION	? atrial activity
RR	690	. INFERIOR INFARCT, ACUTE	ST>0.10mV, T upright, II III aVF
PR		. EXTENSIVE ANTERIOR INFARCT, ACUTE (LAD)	ST >0.20mV, V1-V6
QRSD	79	. BASELINE WANDER IN LEAD(S) V6	
QT	294		
QTcB	354		
QTcF	333		
--AXIS--			
P			
QRS	238		
T	131		

- ABNORMAL ECG -

>>> Acute MI <<<

12 Lead; Standard Placement Unconfirmed Diagnosis



Device: Speed: 25 mm/sec Limb: 10 mm/mV Chest: 10.0 mm/mV F 60~ 0.15-150 Hz 100B CL P?